MADARAPU SRINIVAS 12/09/2020 10:45:16

50 Years Male SRINIVASA HEART CENTRE,HNK,WGL.

Rate	68
RR	882
PR	164
QRSD	88
QT	406
QTcB	432
QTcF	423
--AXIS--	
P	65
QRS	49
T	45

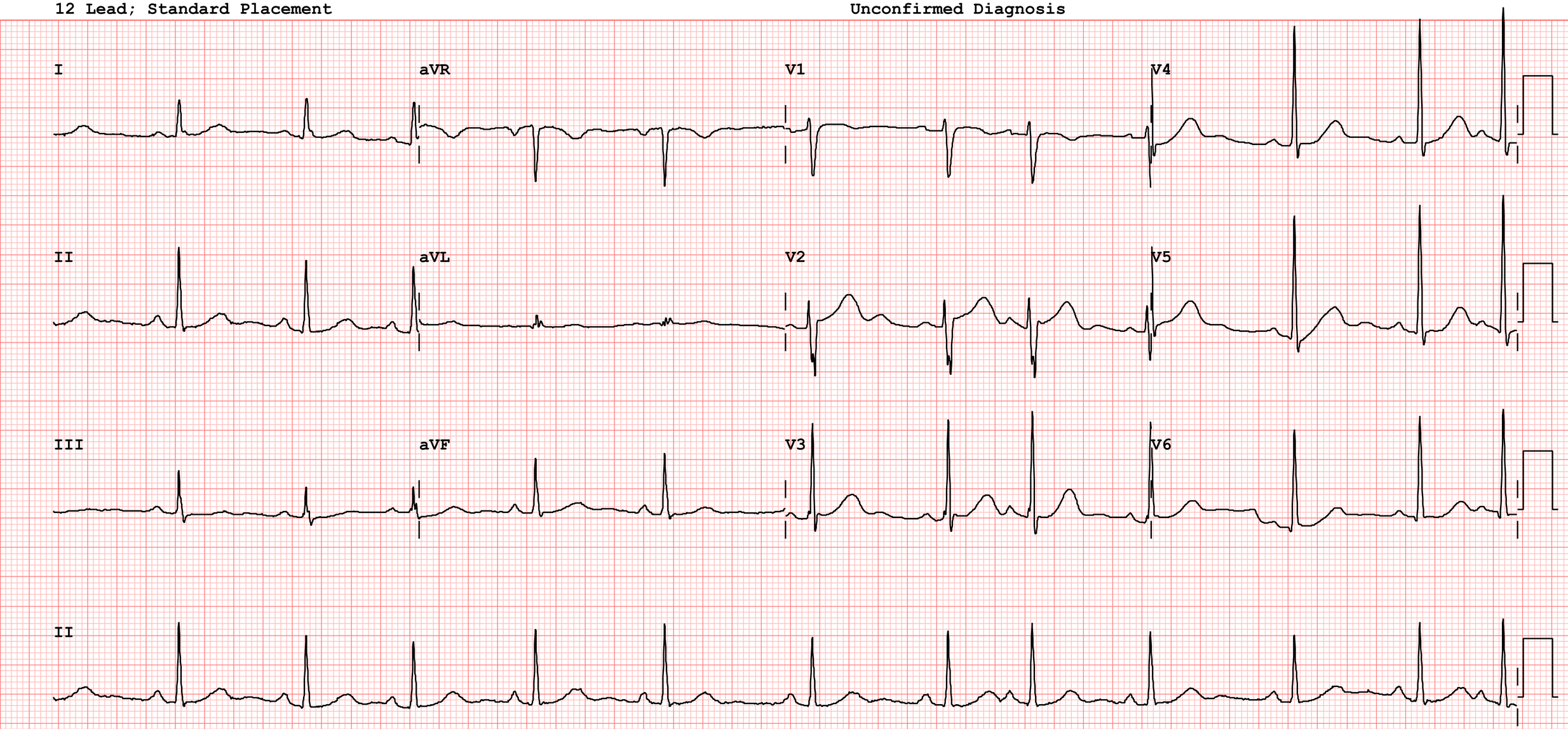
. SINUS RHYTHM.....normal P axis, V-rate 50- 99

. ATRIAL PREMATURE COMPLEX.....SV complex w/ short R-R interval

- OTHERWISE NORMAL ECG -

12 Lead; Standard Placement

Unconfirmed Diagnosis



Device: Speed: 25 mm/sec Limb: 10 mm/mV Chest: 10.0 mm/mV F 60~ 0.15-150 Hz 100B CL P?